# Convergence insufficiency with unilateral exophoria at near in schizophrenia and bipolar disorder – a preliminary study

Adrian A. Chrobak<sup>1</sup>, Katarzyna Siuda<sup>1</sup>, Michał Biela<sup>1</sup>, Aleksandra Arciszewska<sup>1</sup>, Marcin Siwek<sup>2</sup>, Maciej W. Pilecki<sup>3</sup>, Dominika Dudek<sup>2</sup>

<sup>1</sup>Students' Scientific Association of Affective Disorders, Jagiellonian University Medical College Supervisor: prof. dr hab. n. med. D. Dudek

<sup>2</sup>Department of Affective Disorders Chair of Psychiatry, Jagiellonian University Medical College Head: prof. dr hab. n. med. D. Dudek

> <sup>3</sup>Department of Adult Psychiatry, Krakow University Hospital Acting head of the Department: dr n. med. M.W. Pilecki

#### Summary

**Objectives**. The study describes an abnormal convergence symptom, i.e. unilateral exophoria at near, in patients with schizophrenia (SZ) and bipolar disorder (BD). The aim of this paper is to present the symptom and discuss its possible explanations.

**Methods.** 29 patients with SZ, 15 patients with BD and 20 healthy controls (HC) took part in the study. The neurological assessment was done with International Co-operative Ataxia Rating Scale (ICARS) and Neurological Evaluation Scale (NES).

**Results.** The abnormal vergence pattern was observed in 12 patients with SZ, 1 patient with BD and 0 HC. Symptom appeared statistically more often in SZ patients than in BD patients and HC. SZ patients with vergence symptom performed significantly worse in oculomotor and dysarthia subscores of ICARS.

**Conclusions**. The symptom can be linked to disruptions in cortico-ponto-cerebellar network and midbrain. It was the only neurological symptom that differed SZ and BD groups, thus it might be used in differential diagnosis. Further research is needed to obtain a full clinical description of the symptom

Keywords: convergence insufficiency, eye movement disorders, cerebellum

The study was not sponsored.

#### Introduction

Schizophrenia (SZ) is a complex neurodevelopmental psychiatric illness. Due to its heterogeneous character and subjective methods of diagnosis, growing amount of studies is devoted to the search for the objective signs of SZ [1]. Plenty of neurological impairments, such as imbalanced gait, tremor or frontal release sings have been observed frequently in majority of patients with SZ. Those distinct symptoms have been gathered in the Neurological Evaluation Scale (NES) and called Neurological Soft Sings (NSS) [2]. NSS became an important neurobiological parameter in SZ research. Data suggests that NSS may reflect the general incoordination in sensorimotor processes associated with alterations in the cerebello-thalamo-prefrontal network [3]. Due to their specificity, symptoms measured by NSS hold potential for being SZ endophenotype [4, 5], because of their manifestation from the onset of the disease, in antypsychotic-naïve patients [6] and in healthy subjects with high genetic risk [7, 8]. Moreover, high scores in NSS may be considered as a risk factor of SZ [9].

According to the Andreasen's Cognitive Dysmetria Hypothesis, impairments in the cortico-cerebellar-thalamo-cortical circuits (CCTCC) may lead to schizophrenic symptoms due to the dysfunctions in coordination of mental processes. This "poor coordination" may be a consequence of impaired timing or sequencing of the flow of information, which affect thinking and verbal processes [10]. There are clinical models that search for neural underpinnings of schizophrenic symptoms in cerebellar structure's and functions' deficiency [for review: 11]. Additionally, studies confirm cerebellar engagement in SZ symptoms like hallucinations or delusions [12, 13].

Symptoms that deserve special attention in research on SZ are the abnormalities in eye movements. Chen et al. [14] reported that eye movement abnormalities in SZ patients can be found in tasks that require integrating visual information across space and time with motoroutput, what suggest the CCTC circuits involvement in this symptom. Eye Tracking Dysfunctions (ETD), involving reduced gain in smooth pursuit eye movements and increased compensatory saccades have been widely explored in SZ patients for nearly 30 years. ETD occurring around half of the SZ patients and is likely to have genetic background [15]. The evidence from the eye-tracking studies shows impairments in smooth pursuit and saccadic eye movements in SZ patients and their unaffected relatives [16]. ETD occurrence allows one to distinguish SZ patients from patients with other psychiatric illnesses (depression) and healthy controls. Additionally, the EDT symptoms were observed in patients from different countries, what suggest its intercultural and interracial characteristic [17]. According to Suzuki et al. [18] Eye Tracking Dysfunctions assessed with Exploratory Eye Movement Test might create a diagnostic subtype of SZ. Abnormalities in eye movement are included both in ICARS (International Cooperative Ataxia Rating Scale) and NES scale.

Moreover, smooth pursuit deficits that are commonly found in around half of patients with SZ share common neurocorrelates with eye vergence [19]. Therefore, it was proposed that this type of movement will also be impaired in SZ patients. Unfortunately, the data on convergence insufficiency (CI) in SZ patients is limited. Higher rate of intrusive saccades in vergence tracking in patients diagnosed with SZ than in HC group was reported by Levin et al. [20]. Additionally, in the longitudinal study on children of patients diagnosed with SZ, Schiffman et al. [21] reported a higher rate of eye exam scale and strabismus scale scores in children who later developed a SZ-spectrum disorder, what would imply premorbid characteristic of abnormal vergence movement in SZ. Bolding et al. examined the occurrence of CI in 20 SZ patients and 20 healthy controls [22]. Although no differences in frequency of CI between SZ patients and HC group was noted in this research, 40% of SZ patients reported subjective symptoms associated with CI measured with Convergence Insufficiency Syndrome Survey.

The aim of this paper is to present an abnormal vergence pattern in patients with SZ and BD that occurred during vergence examination included in the NES scale. Our patients presented unilateral exophoria at near, predominantly in the non-dominant eye. Below, we present the symptom and try to analyze its possible explanation and meaning for SZ research. Additionally, we aim at exploring whether the patients presenting the symptom suffer from other neurological deficiencies gathered in the aforementioned scales.

### Methods

### Patients

29 patients who met DSM-IV-TR criteria for SZ, 14 patients who met DSM IV--TR criteria for BD matched for age, treatment duration and ethnicity and 20 healthy controls were examined (see table 1 for participants' characteristics). Patients were recruited from Department of Adult Psychiatry of the Krakow University Hospital in Poland. Inclusion criteria for patients were: state of symptomatic remission and treatment with antipsychotic drugs from the group of dibenzoxazepine (olanzapine, clozapine, quetiapine) as monotherapy. This type of medication was chosen due to its comparable profile of generating the potential neurological side effects. Therefore, we have obtained relative pharmacological homogeneity. In case of patients with BD additional treatment with lamotrigine, valproic acid or carbamazepine was also accepted. Exclusion criteria for patients were alcohol or drug abuse, severe, acute and chronic neurological and somatic diseases, severe personality disorders, treatment other than mentioned above, post eye surgery status e.g. cataract surgery. Table 1 contains medication characteristic of the examined groups.

Medication	<b>SZ</b> n = 29	<b>BD</b> n = 14
CLOZAPINE		
(number of patients,	n = 6	n = 2
mg, mean daily doses ± SD)	341 mg ± 162.5	250 mg ± 70.7

Table 1. Treatment description of patients within examined groups.

table continued on the next page

OLANZAPINE (number of patients, mg, mean daily doses ± SD)	<b>n = 20</b> 15.25 mg ± 5.0	<b>n = 3</b> 13.3 mg ± 5.8
QUETIAPINE (number of patients, mg, mean daily doses ± SD)	<b>n = 3</b> 700 mg ± 100.0	<b>n = 9</b> 437 mg ± 118.8

SZ - schizophrenia, BD - bipolar disorder.

# Healthy controls

HC group consisted of volunteers and was matched for age and ethnicity with clinical group. Exclusion criteria in the control group were similar to the patients' groups, no psychiatric condition in the past and no family history of psychiatric and neurological disorders. All of them signed informed written consent to the assessment. The study was approved by the Jagiellonian University Bioethics Committee. Table 2 contains characteristics of the examined groups.

	-			
Croups(number of oubjects)	Schizophrenia	Bipolar disorder	Healthy controls	
Groups(number of subjects)	n = 29	n = 14	n = 20	
Age in years (mean ± SD)	35.7 ± 11,2	40 ± 13.1	42.3 ± 11.3	
Min. – Max.	20 – 61	21 – 54	22 – 57	
Duration of treatment in years (mean±SD)	11 ± 9.5	9.7 ± 8.3		
Min. – Max.	0 – 34	1.5 – 25		
Sex (men/women)	17/12	1/13	9/11	

Table 2. Participants' characteristics.

# Research methodology

Neurological impairments level was assessed using the International Co-operative Ataxia Rating Scale (ICARS) [23], and The Neurological Evaluation Scale (NES) [2]. During convergence assessment subjects were instructed to follow the tip of a pen with their eyes as it is moved toward the nose. 5 patients revealing described symptom were recorded. The subjects signed consent for revealing photos of their eyes in this publication. In order to evaluate of dominant eye, patient was asked to form a "lunette" with his both hands, and to look through it. The chosen eye was counted as dominant eye.

# Statistical analysis

Statistical analysis was performed using STATISCTICA software. In case of normal distribution of data, t-test was applied in order to assess differences between examined

groups. If the data had non-normal distribution, U Mann-Whitney test was used. Additionally, Chi-square test was used to analyze relations between examined variables. Due to low subject count, Yates correction was applied and the adjusted p values are presented.

## Results

The control group, SZ and BD patients did not differ significantly in age. There was no significant difference between SZ and BD patients in duration of treatment. The abnormal vergence pattern occurred in 12 out of 29 SZ patients (41%), 1 out of 14 BD patients (7%) and 0 healthy controls. Symptom occurred significantly more often in group of SZ patients in comparison with BD patients (Chi<sup>2</sup>(1, N = 43) = 3.75, p = 0.05) and healthy control group ((Chi<sup>2</sup> (1, N = 49) = 3.75, p = 0.003). As only one patient with BD presented the abnormal vergence pattern, further analysis will focus on the SZ group with the symptom. This group consisted of 5 women and 7 men with mean age of 33.25 years (SD = 9.13, range 20–52) and mean duration of treatment of 8.59 years (SD = 8.9, range 0-27). The two tailed binomial test revealed that significant majority of SZ patients presenting the symptom revealed exophoria at near of their non-dominant eye (10 out of 12 patients, p = 0.02). Picture 1 presents SZ patient's eyes in the vergence task.



Picture 1. One of SZ patients with abnormal vergence symptom before the fixation task, looking at the tip of the pen.

In the picture 2 abnormal vergence pattern is presented with a clear exophoria at near in the left eye. The same patient is presented in both pictures.

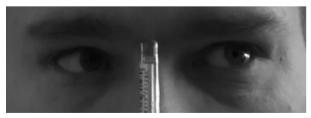

Picture 2. The patient from Photo 1 performing the convergence task. His task was to follow the tip of a pen with his eyes as it is moved toward the nose. The closer to the nose was the pen, the broader exophoria in his left eye was observed.

The analysis of ICARS and NES scores showed that SZ patients presented significantly higher scores in ICARS and NSS scales than HC group in all of their subscales (p < 0.01). There were no significant differences between SZ and BD patients in ICARS, NSS or any of their subscales. SZ patients with abnormal vergence pattern revealed significantly higher scores in ICARS dysarthria (U = 55, z = -2.06, p = 0.04) and oculomotor (t (13.6) = -2.42, p = 0.03) subscales. Table 3 presents the detailed comparison between SZ patients with and without the symptom.

· · · · · · · · · · · · · · · · · · ·				
	SZ patients			
	with vergence symptom n = 12	Without vergence symptom n = 17		
Age (mean years ± SD)	33 ± 9	37 ± 12		
Sex (men/women)	7/5	10/7		
Duration of treatment (mean years ± SD)	8.6± 8.9	12.7± 9.9		
Medication (number of patients, mg, mean daily doses ± SD)				
CLOZAPINE	<b>n = 2</b> 300 mg ± 141.4	<b>n = 4</b> 362.5 mg ± 188.7		
OLANZAPINE	<b>n = 10</b> 17 mg ± 4.2	<b>n = 10</b> 13.5 mg ± 5.3		
QUETIAPINE	n = 0 	<b>n = 3</b> 700 mg ± 100.0		
ICARS results (mean score ± SD, significant differences p < 0.05 in bold)				
GENERAL	13 ± 9	12 ± 5		
OCULOMOTOR	3 ± 2	1 ± 1		
DYSARTHRIA	2 ± 2	1 ± 1		
POSTURE	3 ± 3	3 ± 2		
KINETIC	5 ± 4	7 ± 4		

 Table 3. The detailed comparison of SZ patients with and without the abnormal vergence symptom.

### Discussion

In this study 2/5 of examined SZ patients revealed convergence insufficiency (CI) with unilateral exophoria at near. To our knowledge this is the first report indicating a presence of such symptom in this clinical group. The presence of vergence abnormalities in patients with SZ was noted before by Flach et al. [24], however, the symptoms did not adopt such a clear form as in case of our patients. Interestingly, Bolding et al. [22] failed to proof differences in CI between SZ patients and healthy controls. Those inconsistencies of results may be caused by relatively small groups of patients examined and different methods of vergence assessment. This indicates the need for further investigation of this issue on a larger sample to reveal significance of this symptom and its potential for being an endophenotype of SZ.

To our knowledge there is no data concerning unilateral exophoria or convergence insufficiency as a side effect of olanzapine, clozapine or quetiapine. There was only one patient with BD, who presented the symptom, even though patients with BD were taking additional normothymic medication which could have potentially influenced the neurological assessment, resulting in e.g. double vision or ataxia. The symptom group in our study comprised two first episode patients and the range of treatment's duration in SZ group was 0-27 years. Such a wide range of treatment duration and the fact that the onset time of the vergence symptom is not know makes us hypothesize that the observed symptom is more likely associated with the illness rather than the treatment. Notwithstanding, we recommend future evaluation of our findings on neuroleptic naïve groups of patients.

There were no significant differences between scores in NSS and ICARS between patients with SZ and BD. These results are consistent with recent studies indicating that NSS can discriminate SZ from major depression, but not BD [25]. However, in this study the convergence insufficiency presented as unilateral exophoria at near occurred significantly more often in the group of SZ than in the BD, pointing out the possibility of this symptom to be neurological soft sign with a potential to distinguish this two groups in future studies. Basing on that data we assume that this symptom may be etiologically associated with SZ. This finding is also consistent with studies revealing lowered dynamic vergence in SZ [26]. Due to the fact that described symptom occurred only in one patient with BD it is difficult to conclude what characteristics contribute to its occurrence. However it is worth mentioning that this patient obtained the highest score in NSS, compared to the other BD patients.

The pathway controlling convergence includes brainstem, subcortical, and cortical structures. Animal studies revealed that pre-motor neurons encoding convergence are localized in the mesencephalic reticular formation, dorsal and lateral to the motor nuclear complex [27, 28]. Parietal-occipital cortex of monkeys comprise recognized group of neurons that fire prior to the maximum velocity of ocular convergence [29]. It is also believed that in humans CI associated with brain injury express permanent damage of cortical brain structures and the mesencephalic [30, 31]. Due to the fact that patients with SZ reveal reduced midbrain volume [32] it cannot be ruled out that the structures of mesencephalic reticular formation may also be disrupted. Additionally, it is possible that the observed syndrome is a consequence of enlarged cerebral ventricles, especially the cerebral aqueduct, as this structure contains the oculomotor nuclei. The enlargement of ventricles is one of the most replicated findings in research on biological background of SZ [33]. Moreover, the eye movement abnormalities as a consequence of enlarged ventricles have been reported in patients with hydrocephalus [34].

Interestingly we revealed that patients with SZ presenting unilateral exophoria at near also presented significantly higher scores in both Oculomotor and Dysarthria subscales of ICARS compared to SZ without the symptom. Searching for the common causal component of these symptoms lead us to the hypothesis of cerebellar involvement. Medial part of nucleus reticularistegmentipontis, which receives inputs from the frontal eye field, contains neurons discharging during the vergence. Those neurons projects to the dorsal vermis and the nucleus interpositus in the cerebellum of monkeys - regions corresponding to the emboliform and globose nuclei in humans. The dorsal vermis projects to the fastigial nucleus, containing neurons which are active during a near response. This nucleus projects also to the mentioned mesencephalic reticular formation. Lesions of the oculomotor region of fastigial nucleus result in eye exodeviation [35]. Acoustic analysis and instrumental measurement of patients with cerebellar dysfunction and ataxic dysarthria have revealed that the prolongation of vowel duration correlated with cerebellar eye movement abnormalities. Authors concluded that cerebellar midline structures, such as vermis and fastigial nucleus may also play a role in the coordination of motor speech [36]. The vermis was infrequently reported in the context of the dysarthria before [37], however, speech disturbances were reported to accompany congenital occulomotor apraxia associated with vermal abnormalities [38]. More recent studies suggest that ataxic dysarthria is most commonly associated with bilateral or generalized cerebellar disease, and it is also associated with focal lesions of paravermal, lateral hemispheres and posteromedial regions [39].

Growing number of research indicate the role of the cerebellum in psychiatric illnesses [40]. Numerous studies have reported various abnormalities of structure of the vermis [41] and other parts of cerebellum [3, 40] and its significance in SZ. Interestingly, the vermis and its fastigial nucleus are part of the limbic cerebellum [42], which impairment may cause affective alterations [43]. Its abnormalities have been observed in several psychiatric disorders e.g. SZ and autism [40, 44-46]. It was found that patients with BD also show these abnormalities [41]. In our study, no significant differences between the SZ and BD in cerebellar symptoms were observed. However, the comparison of the cerebellar grey matter reduction of patients with BD and SZ revealed that this reduction is less pronounced in psychotic patients with BD compared to SZ [47]. Basing on this data we suggest that observed symptom may reflect possibly greater disruption of cortico-ponto-cerebellar pathways in SZ than in BD. Unilateral character of this symptom may, in our opinion, refer to stronger networks of dominant eye, which is consistent with observation that during physiological vergence, nondominant eye start diverge slightly faster than dominant eye, reflecting the eyedness of the patient [48].

A small subject sample, lack of broader psychiatric assessment of examined patients and an amateur, non-standardized measurement of convergence constitute strong limitations of our study. Small size of examined group made it impossible to analyze the possible treatment influence on observed vergence pattern. Moreover, we were not able to match participants for gender due to low number of participants with BD and the domination of females in this group (13 females, 1 male). Additionally, more detailed description of the observed symptom was not possible due to non-standardized method of measuring the vergence.

The above study has a preliminary character and its most important aim is to present observed vergence pattern to a broader spectrum of specialist and to call attention on the convergence insufficiency issue in the research of SZ. This phenomenon may be explained by the impairments in the midbrain, cortico-ponto-cerebellar pathways including fastigal nucleus. The evaluation of presented symptom is short and accessible in everyday clinical practice; therefore, it can be easily replicated in future studies. It may be possible that this abnormal vergence pattern will help reducing heterogeneity of SZ patients in genetic studies, support differencing patients with SZ from BD in neurological assessments, or will help recognize patients with potentially higher component of the cerebellar signs.

#### References

- 1. Maric NP, Svrakic DM. *Why schizophrenia genetics needs epigenetics: a review*. Psychiatr. Danub. 2012; 24(1): 2-18.
- Buchanan RW, Heinrichs DW. The NeurologicalEvaluation Scale (NES): a structured instrument for the assessment of neurological signs in schizophrenia. Psychiatry Res. 1989; 27(3): 335-350.
- 3. Mouchet-Mages S, Rodrigo S, Cachia A, Mouaffak F, Olie JP, Meder JF. et al. *Correlations* of cerebello-thalamo-prefrontal structure and neurological soft signs in patients with firstepisode psychosis. Acta Psychiatr. Scand. 2011; 123(6): 451-458.
- Kałużyńska O, Rabe-Jabłońska J. Miękkie objawy neurologiczne jako kandydat na endofenotyp schizofrenii. Psychiatr. Pol. 2014; 48(1): 5-18.
- 5. Chan RC, Gottesman II. *Neurological soft signs as candidate endophenotypes for schizophrenia: a shooting star or a Northern star?* Neurosci. Biobehav. Rev. 2008; 32: 957- 971.
- 6. Dazzan P, Murray RM. *Neurological soft signs in first-episode psychosis: a systematic review.* Br. J. Psychiatry Suppl. 2002; 43: s50-s57.
- Gourion D, Goldberger C, Bourdel MC, Bayle FJ, Millet B, Olie JP. et al. *Neurological soft-signs and minor physical anomalies in schizophrenia: differential transmission within families*. Schizophr. Res. 2003; 63: 181-187.
- Mechri A, Bourdel MC, Slama H, Gourion D, Gaha L, Krebs MO. Neurological soft signs in patients with schizophrenia and their unaffected siblings: frequency and correlates in two ethnic and socioeconomic distinct populations. Eur. Arch. Psychiatry Clin. Neurosci. 2009; 259: 218-226.
- Leask SJ, Done DJ, Crow TJ. Adult psychosis, common childhood infections and neurological soft signs in a national birth cohort. Br. J. Psychiatry 2009; 181: 387-392.
- Andreasen NC, Nopoulos P, O'Leary DS, Miller DD, Wassink T, Flaum M. *Defining the phenotype of schizophrenia: cognitive dysmetria and its neural mechanism*. Biol. Psychiatry 1999; 46: 908-920.

- 11. Shevelkin AV, Ihenatu C, Pletnikov MV. Pre-clinical models of neurodevelopmental disorders: focus on the cerebellum. Rev. Neurosci. 2014; 25(2): 177-194.
- 12. Shergill SS, Brammer MJ, Fukuda R, Williams SC, Murray RM, McGuire PK. *Engagement of brain areas implicated in processing inner speech in people with auditory hallucinations*. Br. J. Psychiatry 2003; 182: 525-531.
- 13. Shin SE, Lee JS, Kang MH, Kim CE, Bae JN, Jung G. Segmented volumes of cerebrum and cerebellum in first episode schizophrenia with auditory hallucinations. Psychiatry Res. 2005; 138: 33-42.
- 14. Chen Y, McBain R, Norton D, Ongur D. Schizophrenia patients show augmented spatialframe illusion for visual and visuomotor tasks. Neuroscience 2011; 172: 419-426.
- 15. Rybakowski JK, Borkowska A, Czerski PM, Hauser J. Dopamine D3 receptor (DRD3) gene polymorphism is associated with the intensity of eye movement disturbances in schizophrenic patients and healthy subjects. Mol. Psychiatry 2001; 6(6): 718-724.
- Levy DL, Holzman PS, Levy DL, Holzm PS. Eye tracking dysfunction and schizophrenia :an overview with special reference to the genetics of schizophrenia. Int. Rev. Psychiatr. 1997; 9(4): 365-372.
- 17. Kojima T, Matsushima E, Ohta K, Toru M, Han YH, Shen YC. et al. *Stability of exploratory* eye movements as a marker of schizophrenia a WHO multi-center study. Schizophr. Res. 2001; 52(3): 203-213.
- Suzuki M, Takahashi S, Matsushima E, Tsunoda M, Kurachi M, Okada T. et al. *Relationships* between exploratory eye movement dysfunction and clinical symptoms in schizophrenia. Psychiatry Clin. Neurosci. 2012; 66(3): 187-194.
- 19. Lynch JC, Tian JR. Cortico-cortical networks and cortico-subcortical loops for the higher control of eye movements. Prog. Brain Res. 2006; 151: 461-501.
- 20. Levin S, Jones A, Stark L, Merrin, EL, Holzman PS. Saccadic eye movements of schizophrenic patients measured by reflected light technique. Biol. Psychiatry 1982; 17: 1277-1287.
- Schiffman J, Maeda JA, Hayashi K, Michelsen N, Sorensen HJ, Ekstrom M. et al. *Premorbid childhood ocular alignment abnormalities and adult schizophrenia-spectrum disorder*. Schizophr. Res. 2006; 81: 253-260.
- 22. Bolding MS, Lahti AC, Gawne TJ, Hopkins KB, Gurler D, Gamlin PD. Ocular convergence deficits in schizophrenia. Front. Psychiatry 2012; 3: 86.
- 23. Storey E, Tuck K, Hester R, Hughes A, Churchyard A. *Interrater reliability of the International Cooperative Ataxia Rating Scale (ICARS)*. Mov. Disord. 2004; 19: 190-192.
- Flach F, Kaplan M, BengelsdorfH, Orlowski B, Friedenthal S, Weisbard J. et al. *Visual perceptual dysfunction in patients with schizophrenic and affective disorders versus control subjects.* J. Neuropsychiatry Clin. Neurosci. 1992; 4: 422-427.
- Zhao Q, Ma YT, Lui SS, Liu WH, Xu T, Yu X. et al. *Neurological soft signs discriminate schizo-phrenia from major depression but not bipolar disorder 2013*. Prog. Neuropsychopharmacol. Biol. Psychiatry 2013; 43: 72-78.
- Bolding MS, Hopkins KB, Lahti AC, Liu L, Gamlin PD. Decreased vergence tracking gain in a cohort of patients with schizophrenia. Fort Lauderdale: Association for Research in Vision and Ophthalmology, Annual Meeting, 4858/D801; 2012.
- 27. Clendaniel RA, Mays LE. Characterstics of antidromically identified oculomotor internuclear neurons during vergence and versional eye movements. J. Neurophysiol. 1994; 71: 1111-1127.

- Mays LE, Gamlin PDR. Neuronal circuitry controlling the near response. Curr. Opin. Neurobiol. 1995; 5: 763-768.
- 29. Gnadt JW, Mays LE. *Neurons in monkey parietal area LIP are tuned for eye-movement parameters in three-dimensional space*. J. Neurophysiol. 1995; 73(1): 280-297.
- Cohen M, Groswasser Z, Barchadski R, Appel A. Convergence insufficiency in brain-injured patients. Brain. Inj. 1989; 3(2): 187-191.
- Kowal L. Ophthalmic manifestations of head injury. Aust. N. Z. J. Ophthalmol. 1992; 20(1): 35-40.
- 32. Nopoulos PC, Ceilley JW, Gailis EA, Andreasen NC. *An MRI study of midbrain morphology in patients with schizophrenia: relationship to psychosis, neuroleptics, and cerebellar neural circuitry.* Biol. Psychiatry 2001; 49(1): 13-19.
- Vita A, Dieci M, Silenzi C, Tenconi F, Giobbo GM, Invernizzi G. Cerebral ventricular enlargement as a generalized feature of schizophrenia: a distribution analysis on 502 subjects. Schizophr. Res. 2000; 44(1): 25-34.
- Aring E, Andersson S, HardAL, Hellstrom A, Persson EK, Uvebrant P. et al. Strabismus, binocular functions and ocular motility in children with hydrocephalus. Strabismus 2007; 15(2): 79-88.
- 35. Wong AM. Eye movement disorders. New York: Oxford University Press; 2008.
- Chiu MJ, Chen RC, Tseng CY. Clinical correlates of quantitative acoustic analysis in ataxic dysarthria. Eur. Neurol. 1996; 36(5): 310-314.
- Gilman S, Kluin KJ. Speech disorders in cerebellar degeneration studied with positron emission tomography. W: Blistzer A, Brin MF, Sasaki CT, Fahn S, Harris KS. ed. Neurologic disorders of the larynx. New York: Thieme Medical Publishers, Inc.; 1992. p. 279-285.
- Jan JE, Kearney S, Groenveld M, Sargent MA, Poskitt KJ. Speech, cognition, and imaging studies in congenital ocular motor apraxia. Dev. Med. Child. Neurol. 1998; 40(2): 95-99.
- 39. Spencer KA, Slocomb DL. The neural basis of ataxic dysarthria. Cerebellum 2007; 6(1): 58-65.
- 40. Chrobak AA, Siuda K, Tereszko A, Siwek M, Dudek D. *Psychiatric disorders and the cerebellar structure and functions an overview of the latest research*. Psychiatria 2014; 11: 15-22.
- Schmitt A, Schulenberg W, Bernstein HG, Steiner J, Schneider-Axmann T, Yeganeh-Doost P. et al. *Reduction of gyrification index in the cerebellar vermis in schizophrenia: a post-mortem study.* World J. Biol. Psychiatry 2011; 12(1): 99-103.
- 42. Schmahmann JD, Weilburg JB, Sherman JC. *The neuropsychiatry of the cerebellum insights from the clinic*. Cerebellum 2007; 6(3): 254-267.
- Siuda K, Chrobak AA, Starowicz-Filip A, Tereszko A, Dudek D. Zaburzenia emocjonalne u pacjentów z uszkodzeniem móżdźku – studium przypadków. Psychiatr. Pol. 2014; 48(2): 289-297.
- Bryńska A. W poszukiwaniu przyczyn zaburzeń ze spektrum autyzmu neuroobrazowanie funkcjonalne (część II). Psychiatr. Pol. 2012; 46(7): 1061-1071.
- 45. Gerhant A, Olajossy M, Olajossy-Hilkesberger L. Neuroanatomiczne, genetyczne i neurochemiczne aspekty autyzmu dziecięcego. Psychiatr. Pol. 2013; 47(6): 1101-1111.
- Bryńska A. W poszukiwaniu przyczyn zaburzeń ze spektrum autyzmu neuroobrazowanie strukturalne (część I). Psychiatr. Pol. 2012; 46(6): 1053-1060.
- Yuksel C, McCarthy J, Shinn A, Pfaff DL, Baker JT, Heckers S. et al. Gray matter volume in schizophrenia and bipolar disorder with psychotic features. Schizophr. Res. 2012; 138(2-3): 177-182.

48. Cheng CY, Yen MY, Lin HY, Hsia WW, Hsu WM. Association of ocular dominance and anisometropic myopia. Invest. Ophthalmol. Vis. Sci. 2004; 45(8): 2856-2860.

Address: Adrian Chrobak Students' Scientific Association of Affective Disorders, Jagiellonian University Medical College 31-501 Kraków, Kopernika Str. 21a